David V. Feliciano, MD, FACS Grace S. Rozycki, MD, FACS

of solid organ

injury

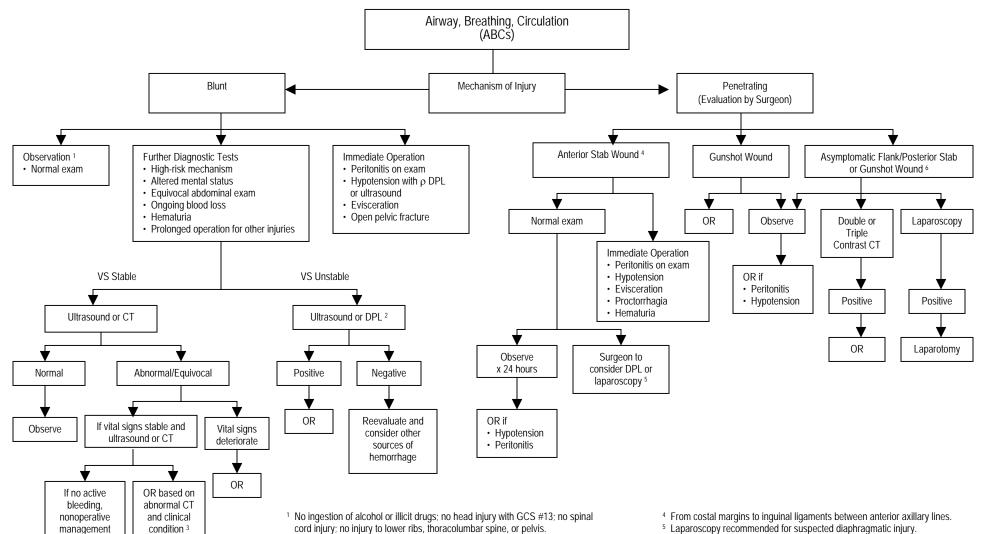

² If ultrasound used, rule out pericardial tamponade before evaluating abdomen.

injury, bowel wall thickening, peripancreatic fluid, free air.

³ Abnormal CT-intraabdominal fluid (not blood density), blood without solid organ

- ⁵ Laparoscopy recommended for suspected diaphragmatic injury.
- ⁶ Flank = From 6th intercostal space to iliac crest between anterior and/or posterior axillary lines; Back = From 7th intercostal space to iliac crest posterior to posterior axillary line.